

<b>Patient Name</b>	Mrs. RAM KAUR	<b>Client Name</b>	RLC Path Lab, Gurgaon.	<b>Specimen Received</b>	05/07/2018
<b>Age/Sex</b>	66/F	<b>Client Code</b>	MolQ1514P	<b>Specimen Type</b>	Tissue
<b>Patient ID</b>	011807050226	<b>Ref. Doctor</b>		<b>Collection Date</b>	05/07/2018
<b>Specimen ID</b>	MOLQ/B-651/18			<b>Report Date</b>	09/07/2018

## SURGICAL PATHOLOGY REPORT

### THYROID GLAND.

#### DIAGNOSIS

**GOITRE.  
KINDLY, CO-RELATE RADIOLOGICALLY.**

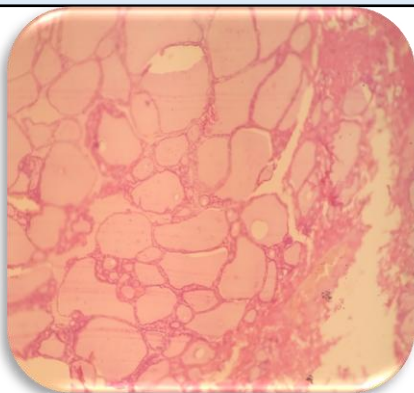

#### SPECIMEN

Thyroid Gland.

#### GROSS

Received two greyish white tissue piece. Size 4.0 x 2.5, 4.5 x 2.9 cm.

#### Microscopy

- Section examined shows capsule with fibro collagenous tissue with follicles of multiple sized lined by cuboidal cells filled with colloid.

**Note :** All biopsy specimen will be stored for 15 (fifteen)days, block and slides for 5(five) years only from the time of receipt at the laboratory. No request ,for any of the above ,will be entertained after the due date.

#### Reference

- Rosai and Ackerman's Surgical Pathology.
- Modern Surgical Pathology.

**Gulshan Yadav, MD  
Consultant Pathologist**