

Patient Name	Mrs. MEENAKSHI	Client Name	Kaushik Laboratory,	Specimen Received	04/07/2018
Age/Sex	25/M		Gurgaon.	Specimen Type	Tissue
Patient ID	011807040106	Client Code	MolQ1566P	Collection Date	04/07/2018
Specimen ID	MOLQ/B-642-18	Ref. Doctor		Report Date	09/07/2018

SURGICAL PATHOLOGY REPORT

ABDOMEN.

DIAGNOSIS

INFLAMMATORY LESION.

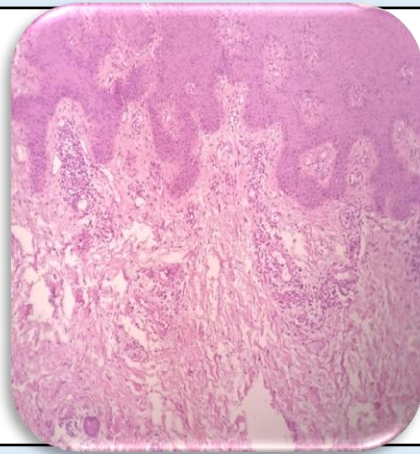

SPECIMEN

Abdomen.

GROSS

Received 1.0 x 1.0 cm greyish white tissue piece.
E/A

Microscopy

- Section examined shows Squamous lining epithelial with fibro collagenous tissue. Muscle bundles, blood vessel and mononuclear inflammatory cell, polymorphs and histiocytes.

Note : All biopsy specimen will be stored for 15 (fifteen)days, block and slides for 5(five) years only from the time of receipt at the laboratory. No request ,for any of the above ,will be entertained after the due date.

Reference

- Rosai and Ackerman's Surgical Pathology.
- Modern Surgical Pathology.

A handwritten signature in black ink, appearing to read 'Gulshan', written over a light blue rectangular background.

Gulshan Yadav, MD
Consultant Pathologist