

Patient Name	Mrs. RAJ KIRAN	Client Name	Yadav Lab-B	Specimen Received	03/07/2018
Age/Sex	28/F		Bhiwari.	Specimen Type	Tissue
Patient ID	011807030031	Client Code	MOLQ1095CM	Collection Date	03/07/2018
Specimen ID	MOLQ/B-635-18	Ref. Doctor		Report Date	07/07/2018

SURGICAL PATHOLOGY REPORT

LEFT ADNEXAL MASS.

DIAGNOSIS

HAEMORRHAGIC CYST.

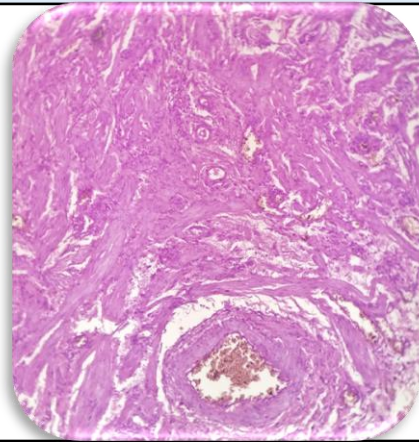

SPECIMEN

Left Adnexal Mass.

GROSS

Received 3.0 x 4.0 cm greyish white tissue piece with tube.

Microscopy

1. Section examined shows ovarian tissue with blood vessels and fibro collagenous tissue with large number of RBCs.
2. No trophoblastic cells seen.
3. No villi seen.
4. Tube is unremarkable.

Note : All biopsy specimen will be stored for 15 (fifteen)days, block and slides for 5(five) years only from the time of receipt at the laboratory. No request ,for any of the above ,will be entertained after the due date.

Reference

- i) Rosai and Ackerman's Surgical Pathology.
- ii) Modern Surgical Pathology.

Gulshan Yadav, MD
Consultant Pathologist