

Patient Name	Mr. KAPIL	Client Name	Vedic Hospital , Gurgaon.	Specimen Received	02/07/2018
Age/Sex	24/M	Client Code	MolQ1492CM	Specimen Type	Tissue
Patient ID	011807020240	Ref. Doctor		Collection Date	02/07/2018
Specimen ID	MOLQ/B-631/18			Report Date	04/07/2018

SURGICAL PATHOLOGY REPORT

APPENDIX.

DIAGNOSIS

ACUTE APPENDICITIS.

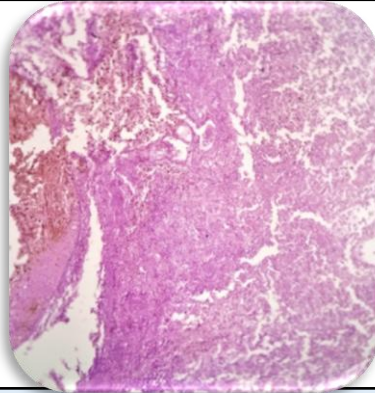

SPECIMEN

Appendix.

GROSS

Received 5.2 X 1.0 cm tubular tissue piece.

Microscopy

1. Section examined shows lymphoid follicles with ulcerative mucosa.
2. Deeper tissue shows inflammatory cells.

Note : All biopsy specimen will be stored for 15 (fifteen) days, block and slides for 5 (five) years only from the time of receipt at the laboratory. No request ,for any of the above ,will be entertained after the due date.

Reference

- i) Rosai and Ackerman's Surgical Pathology.
- ii) Modern Surgical Pathology.

A handwritten signature in black ink, appearing to read 'Gulshan'.

**Gulshan Yadav, MD
Consultant Pathologist**