**Patient Name** Mr. RAVI YADAV **Client Name** Wry Rajeev Hospital, Specimen Received 02/07/2018 Pataudi. Age/Sex 19/M Specimen Type Tissue Patient ID 011807020101 **Client Code** MOLQ1093P 02/07/2018 **Collection Date** Specimen ID MOLQ/B-628-18 Ref. Doctor 04/07/2018 **Report Date** 

# SURGICAL PATHOLOGY REPORT

Left Wrist Cyst.

#### **DIAGNOSIS**

# BENIGN MESENCHYMAL LESION.

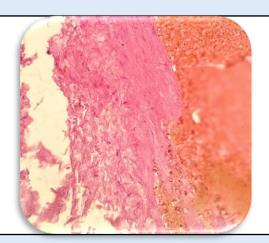

### **SPECIMEN**

Left Wrist Cyst.

### **GROSS**

Received 1.0 x 1.0 cm greyish white tissue piece.

## Microscopy

- 1. Section examined shows fibrocollagenous tissue with squamous epithelial cells lining, blood vessels and large number of RBCs.
- 2. No granuloma seen.
- 3. No malignant cells seen.

**Note**: All biopsy specimen will be stored for 15 (fifteen)days, block and slides for 5(five) years only from the time of receipt at the laboratory. No request ,for any of the above ,will be entertained after the due date.

#### Reference

- i) Rosai and Ackerman's Surgical Pathology.
- ii) Modern Surgical Pathology.

Gulshan Yadav, MD Consultant Pathologist

Report generated at MolQ Laboratory, Gurgaon