

Patient Name	Mrs. RASHMI SAHAY	Client Name	Chirag Diagnostics,	Specimen Received	01/07/2018
Age/Sex	30/F		Gurgaon.	Specimen Type	Tissue
Patient ID	011807010025	Client Code	MolQ1214CM	Collection Date	01/07/2018
Specimen ID	MOLQ/B-624-18	Ref. Doctor		Report Date	04/07/2018

SURGICAL PATHOLOGY REPORT

LEFT GLUTEAL SINUS.

DIAGNOSIS

GRANULATION TISSUE

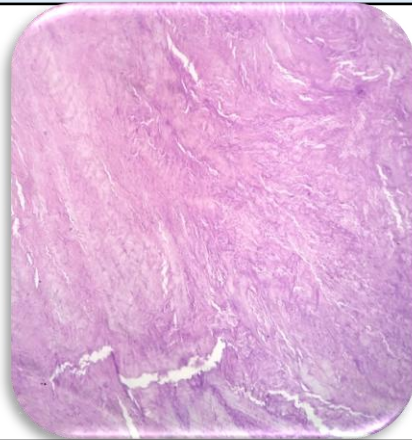

SPECIMEN

Left Gluteal Sinus .

GROSS

Received two greyish white tissue piece. Size: 4.0 x 1.2, 4.5 x 1.1 cms.

Microscopy

1. Section examined shows autolytic changes with fibro collagenous tissue, muscle bundles, blood vessels and inflammatory cells.
2. No granuloma seen.
3. No malignant cells seen.

Note : All biopsy specimen will be stored for 15 (fifteen)days, block and slides for 5(five) years only from the time of receipt at the laboratory. No request ,for any of the above ,will be entertained after the due date.

Reference

- i) Rosai and Ackerman's Surgical Pathology.
- ii) Modern Surgical Pathology.

Gulshan Yadav, MD
Consultant Pathologist