

<b>Patient Name</b>	Mr. Naveen	<b>Client Name</b>	Civil Hospital-P Gurgaon.	<b>Specimen Received</b>	30/06/2018
<b>Age/Sex</b>	20/M	<b>Client Code</b>	MolQ1681P	<b>Specimen Type</b>	Tissue
<b>Patient ID</b>	011806300228	<b>Ref. Doctor</b>		<b>Collection Date</b>	30/06/2018
<b>Specimen ID</b>	MOLQ/B-622/18			<b>Report Date</b>	03/07/2018

## SURGICAL PATHOLOGY REPORT

### APPENDIX.

#### DIAGNOSIS

**ACUTE APPENDICITIS.**

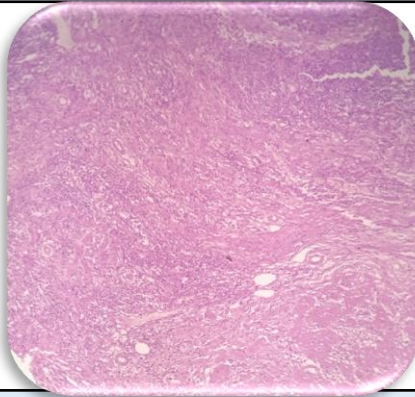

#### SPECIMEN

Appendix.

#### GROSS

Received 5.0 x 1.2cm Appendix cut section shows fecolith.

#### Microscopy

1. Section examined shows sub mucosal glands, (Fibrocollagenous tissue) blood vessel and inflammatory cell.

**Note :** All biopsy specimen will be stored for 15 (fifteen)days, block and slides for 5(five) years only from the time of receipt at the laboratory. No request ,for any of the above ,will be entertained after the due date.

#### Reference

- i) Rosai and Ackerman's Surgical Pathology.
- ii) Modern Surgical Pathology.

A handwritten signature in black ink, appearing to read 'Gulshan', written over a light blue rectangular background.

**Gulshan Yadav, MD**  
Consultant Pathologist