

Patient Name	Mr. MOHD YOUSUF	Client Name	A-One Collection Centre,	Specimen Received	23/06/2018
Age/Sex	55/M		Jammu & Kashmir	Specimen Type	Tissue
Patient ID	041806220012	Client Code	MolQ1767P	Collection Date	23/06/2018
Specimen ID	MOLQ/B-608-18	Ref. Doctor		Report Date	02/07/2018

SURGICAL PATHOLOGY REPORT

LEFT THIGH.

DIAGNOSIS

BENIGN MESENCHYMAL LESION.

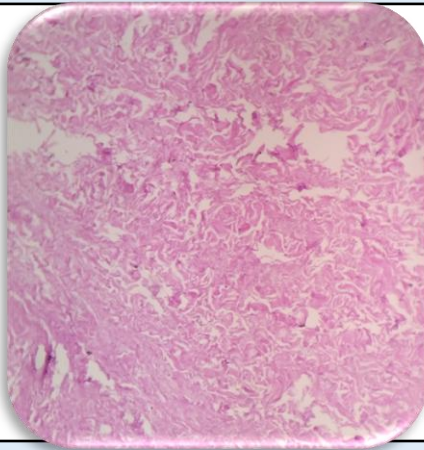

SPECIMEN

Left Thigh.

GROSS

Received autolyzed 2.0 x 1.8 cms cystic tissue piece.

Microscopy

1. Section examined shows autolytic changes with lose of cellular details with fibrocollagenous tissue.
2. Stroma shows mature adipose cells, blood vessels.
3. No granuloma seen.
4. No malignant cells seen in the received sample.

Note : All biopsy specimen will be stored for 15 (fifteen)days, block and slides for 5(five) years only from the time of receipt at the laboratory. No request ,for any of the above ,will be entertained after the due date.

Reference

- i) Rosai and Ackerman's Surgical Pathology.
- ii) Modern Surgical Pathology.

Gulshan Yadav, MD
Consultant Pathologist