

Patient Name	Mrs. ZULAIKHA/KUBAN	Client Name	A-One Collection Centre, Jammu & Kashmir	Specimen Received	23/06/2018
Age/Sex	60/F	Client Code	MolQ1767P	Specimen Type	Tissue
Patient ID	041806220011	Ref. Doctor		Collection Date	23/06/2018
Specimen ID	MOLQ/B-607/18			Report Date	28/06/2018

SURGICAL PATHOLOGY REPORT

GALL BLADDER.

DIAGNOSIS

CHOLECYSTITIS WITH CHOLILITHIASIS.

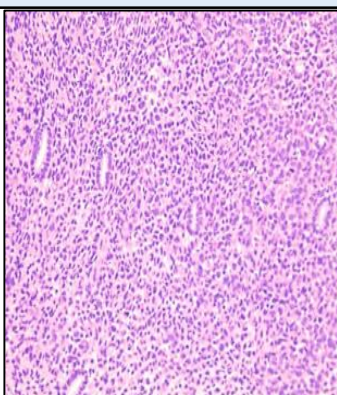

SPECIMEN

Gall Bladder.

GROSS

- 1) Received 6.2x3cm long gall bladder.
- 2) Cut section shows stone.

Microscopy

- 1) Section examined shows ulcerative mucosa and rokitansky aschoff sinus with fibrocollagenous tissue.

Note : All biopsy specimen will be stored for 15 (fifteen) days, block and slides for 5 (five) years only from the time of receipt at the laboratory. No request, for any of the above, will be entertained after the due date.

Reference

- i) Rosai and Ackerman's Surgical Pathology.
- ii) Modern Surgical Pathology.

A handwritten signature in black ink, appearing to read 'Gulshan', written over a white rectangular background.

Dr. Gulshan Yadav, MD
Consultant Pathologist