

Patient Name	Mrs. BABITA	Client Name	Lalita Memorial Hospital	Specimen Received	24/06/2018
Age/Sex	38/F		Pvt. Ltd. (Rewari)	Specimen Type	Tissue
Patient ID	011806 240192	Client Code	MolQ1652P	Collection Date	24/06/2018
Specimen ID	MOLQ/B-606/18	Ref. Doctor		Report Date	28/06/2018

SURGICAL PATHOLOGY REPORT

GALL BLADDER.

DIAGNOSIS

CHOLECYSTITIS WITH CHOLILITHIASIS.

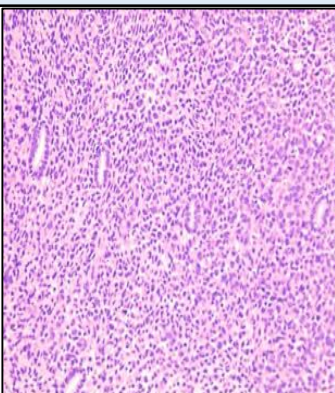

SPECIMEN

Gall Bladder.

GROSS

- 1) Received 6.2x3cm long gall bladder.
- 2) Cut section shows stone.

Microscopy

- 1) Section examined shows ulcerative mucosa and rokitansky aschoff sinus with fibrocollagenous tissue.

Note : All biopsy specimen will be stored for 15 (fifteen)days, block and slides for 5(five) years only from the time of receipt at the laboratory. No request ,for any of the above ,will be entertained after the due date.

Reference

- i) Rosai and Ackerman's Surgical Pathology.
- ii) Modern Surgical Pathology.

Dr. Gulshan Yadav, MD
Consultant Pathologist