

Patient Name	Mrs. SANGEETA W/O HARDEEP	Client Name	Health Medicos,	Specimen Received	22/06/2018
Age/Sex	34/F		Rohtak	Specimen Type	Tissue
Patient ID	011806220281	Client Code	MolQ1394CM	Collection Date	22/06/2018
Specimen ID	MOLQ/B-602/18	Ref. Doctor		Report Date	28/06/2018

SURGICAL PATHOLOGY REPORT

ENDOMETRIUM.

DIAGNOSIS

EARLY SECRETORY PHASE.

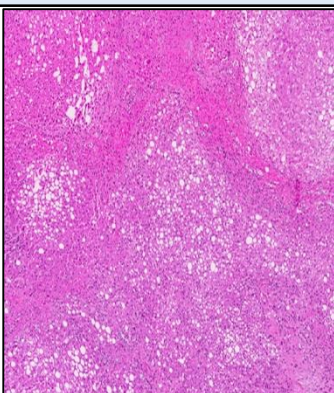

SPECIMEN

Endometrium.

GROSS

- 1) Received multiple greyish white tissue pieces.

Microscopy

- 1) Section examined shows small endometrium glands with cuboidal lining epithelium with round to oval nucleus and blood vessels.
- 2) Stroma shows mononuclear inflammatory cell.
- 3) No granuloma and no malignant cell seen.

Note : All biopsy specimen will be stored for 15 (fifteen)days, block and slides for 5(five) years only from the time of receipt at the laboratory. No request ,for any of the above ,will be entertained after the due date.

Reference

- i) Rosai and Ackerman's Surgical Pathology.
- ii) Modern Surgical Pathology.

A handwritten signature in black ink, appearing to read 'Gulshan', written over a white rectangular background.

Dr. Gulshan Yadav, MD
Consultant Pathologist