

Patient Name	Mrs. Rajni	Client Name	Patient Care Diagnostics,	Specimen Received	20/06/2018
Age/Sex	35/F		Faridabad	Specimen Type	Tissue
Patient ID	011806200247	Client Code	MolQ1774CM	Collection Date	20/06/2018
Specimen ID	MOLQ/B-595/18	Ref. Doctor	SHRI RAM CH. HOSPITAL	Report Date	26/06/2018

SURGICAL PATHOLOGY REPORT

Gall Bladder.

DIAGNOSIS

CHOLECYSTITIS WITH CHOLELITHIASIS.

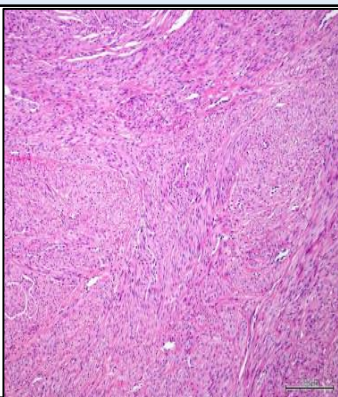

SPECIMEN

Gall Bladder.

GROSS

1) Received 5.1 x 3cms long gall bladder with tiny stones.

Microscopy

1) Section examined shows ulcerative mucosa and rokitansky aschoff sinus with fibrocollagenous tissue.

Note : All biopsy specimen will be stored for 15 (fifteen)days, block and slides for 5(five) years only from the time of receipt at the laboratory. No request ,for any of the above ,will be entertained after the due date.

Reference

- i) Rosai and Ackerman's Surgical Pathology.
- ii) Modern Surgical Pathology.

Dr. Gulshan Yadav, MD
Consultant Pathologist