

Patient Name	Master. ANSHU	Client Name	Vedic Hospital, Gurgaon.	Specimen Received	19/06/2018
Age/Sex	11/M	Client Code	MolQ1492CM	Specimen Type	Tissue
Patient ID	011806190305	Ref. Doctor		Collection Date	19/06/2018
Specimen ID	MOLQ/B-586/18			Report Date	21/06/2018

SURGICAL PATHOLOGY REPORT

APPENDIX.

DIAGNOSIS

ACUTE APPENDICITIS.

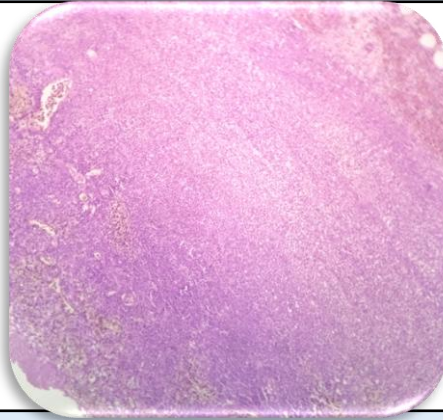

SPECIMEN

Appendix.

GROSS

Received 5.8 x 1.0 cm long appendix.

Microscopy

1. Section examined shows lymphoid follicles with ulcerative mucosa.
2. Deeper tissue shows inflammatory cells.

Note : All biopsy specimen will be stored for 15 (fifteen) days, block and slides for 5 (five) years only from the time of receipt at the laboratory. No request, for any of the above, will be entertained after the due date.

Reference

- i) Rosai and Ackerman's Surgical Pathology.
- ii) Modern Surgical Pathology.

Gulshan Yadav, MD
Consultant Pathologist