

Patient Name	Mrs. SARLA	Client Name	Lalita Memorial Hospital	Specimen Received	18/06/2018
Age/Sex	45/F		Pvt. Ltd. (Rewari)	Specimen Type	Tissue
Patient ID	011806180263	Client Code	MolQ1652P	Collection Date	18/06/2018
Specimen ID	MOLQ/B-580/18	Ref. Doctor		Report Date	21/06/2018

SURGICAL PATHOLOGY REPORT

UTERUS WITH CERVIX WITH BILATERAL ADENXA.

DIAGNOSIS

LEIOMYOMA.

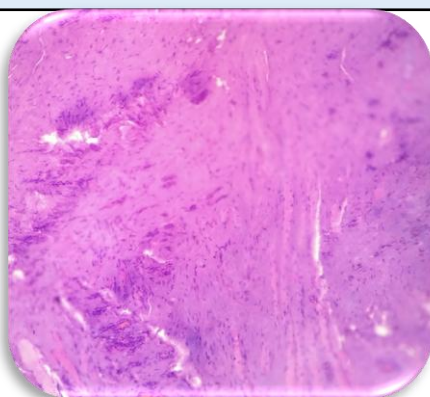

SPECIMEN

Uterus with Cervix with bilateral Adenxa.

Microscopy

Section examined shows

- A) Endometrium shows Proliferative phase.
Myometrium shows muscle bundles.
Cervix shows mononuclear inflammatory cells.
- B) Fibroid shows interlacing muscle bundles.
- C) Ovary shows hemorrhagic cyst and Tube unremarkable.
- D) Other ovary hemorrhagic cyst and Tube unremarkable.

Note : All biopsy specimen will be stored for 15 (fifteen)days, block and slides for 5(five) years only from the time of receipt at the laboratory. No request ,for any of the above ,will be entertained after the due date.

Reference

- i) Rosai and Ackerman's Surgical Pathology.
- ii) Modern Surgical Pathology.


Gulshan Yadav, MD
Consultant Pathologist