

Patient Name	Miss. SHRIKHA	Client Name	Civil Hospital-P	Specimen Received	18/06/2018
Age/Sex	20/M		Gurgoan.	Specimen Type	Tissue
Patient ID	011806180250	Client Code	MolQ1681P	Collection Date	18/06/2018
Specimen ID	MOLQ/B-578-18	Ref. Doctor		Report Date	21/06/2018

SURGICAL PATHOLOGY REPORT

RIGHT BREAST LUMP.

DIAGNOSIS

BENIGN BREAST LESION.

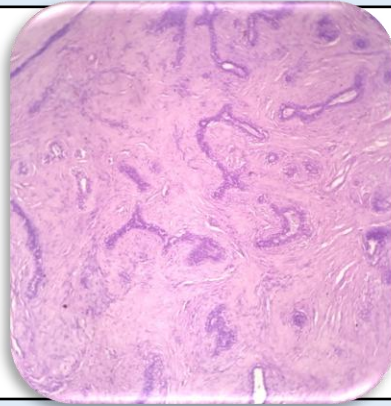

SPECIMEN

Right Breast Lump.

GROSS

Received 3.0 x 2.9 cm greyish white tissue piece, well encapsulated.

Microscopy

1. Section examined shows ducts lined by cuboidal lining epithelium having small round nucleus surrounded by fibrocollagenous tissue.

Note : All biopsy specimen will be stored for 15 (fifteen)days, block and slides for 5(five) years only from the time of receipt at the laboratory. No request ,for any of the above ,will be entertained after the due date.

Reference

- i) Rosai and Ackerman's Surgical Pathology.
- ii) Modern Surgical Pathology.

**Gulshan Yadav, MD
Consultant Pathologist**