

Patient Name	Mr. UDAY SINGH	Client Name	Lifeaid Wellness Centre	Specimen Received	18/06/2018
Age/Sex	28/M		Gurgaon.	Specimen Type	Tissue
Patient ID	011806180009	Client Code	MolQ1232CM	Collection Date	18/06/2018
Specimen ID	MOLQ/B-577-18	Ref. Doctor		Report Date	20/06/2018

SURGICAL PATHOLOGY REPORT

INFLAMED CYST.

DIAGNOSIS

BENIGN HYPERKERATOTIC LESION WITH FOREIGN BODY TYPE OF REACTION.

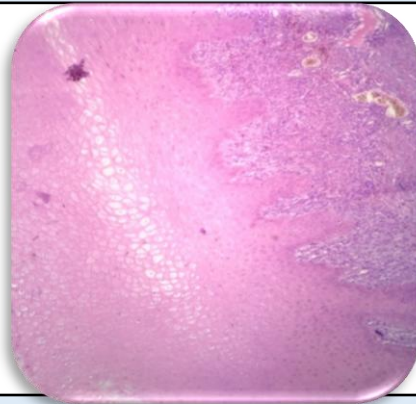

SPECIMEN

Inflamed Cyst

GROSS

Received 5.0 x 2.1 cm greyish white tissue piece with skin.

Microscopy

1. Section examined shows squamous epithelial lining with small round nucleus, mild hyperkeratosis with keratin flakes.
2. Deeper tissue shows polymorphs, lymphocytes and multinucleated giant cells.

Note : All biopsy specimen will be stored for 15 (fifteen)days, block and slides for 5(five) years only from the time of receipt at the laboratory. No request ,for any of the above ,will be entertained after the due date.

Reference

- i) Rosai and Ackerman's Surgical Pathology.
- ii) Modern Surgical Pathology.

Gulshan Yadav, MD
Consultant Pathologist