

Patient Name	Miss. POOJA	Client Name	Patient Care Diagnostics,	Specimen Received	16/06/2018
Age/Sex	16/F		Faridabad	Specimen Type	Tissue
Patient ID	011806160168	Client Code	MolQ1774CM	Collection Date	16/06/2018
Specimen ID	MOLQ/B-574/18	Ref. Doctor	OM HOSPITAL	Report Date	19/06/2018

SURGICAL PATHOLOGY REPORT

RIGHT SIDE BREAST LUMP

DIAGNOSIS

BENIGN BREAST LESION.

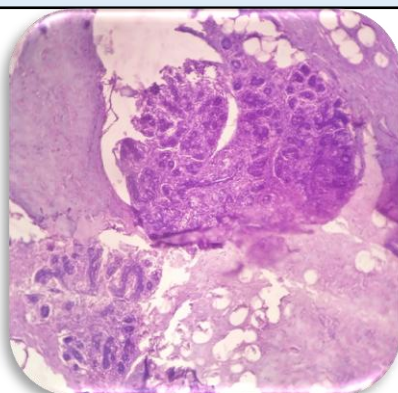

SPECIMEN

Right Side Breast Lump.

GROSS

Received 3 tissue pieces greyish white tissue piece.
Size: 4.0 x 3.0, 3.0 x 2.5, 3.8 x 2.0 cms.

Microscopy

1. Section examined shows ducts lined by cuboidal lining epithelium with small round nucleus surrounded by fibrocollagenous tissue.
2. No granuloma seen.
3. No malignant cells seen.

Note : All biopsy specimen will be stored for 15 (fifteen)days, block and slides for 5(five) years only from the time of receipt at the laboratory. No request ,for any of the above ,will be entertained after the due date.

Reference

- i) Rosai and Ackerman's Surgical Pathology.
- ii) Modern Surgical Pathology.

Gulshan Yadav, MD
Consultant Pathologist