

Patient Name	Mrs. DHANWANTI	Client Name	Navastha Diagnostics,	Specimen Received	12/06/2018
Age/Sex	25/F		Gurgoan.	Specimen Type	Tissue
Patient ID	011806120229	Client Code	MOLQ1049P	Collection Date	12/06/2018
Specimen ID	MOLQ/B-548/18	Ref. Doctor	Dr. B.S POPAT	Report Date	18/06/2018

SURGICAL PATHOLOGY REPORT

LEFT ADNEXAL MASS ECTOPIC.

DIAGNOSIS

LEFT TUBAL ECTOPIC PREGNANCY.

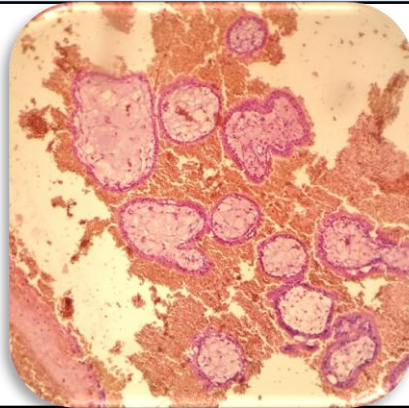

SPECIMEN

Left Adnexal Mass Ectopic.

GROSS

Received 7.0 x 1.3 cms long tubular tissue piece. Cut section shows blood clot.

Microscopy

1. Section examined shows trophoblastic cells and blood clot

Note : All biopsy specimen will be stored for 15 (fifteen) days, block and slides for 5 (five) years only from the time of receipt at the laboratory. No request, for any of the above, will be entertained after the due date.

Reference

- i) Shafers 7th Edition,
- ii) Rosai and Ackerman's Surgical Pathology.
- ii) Modern Surgical Pathology.

Gulshan Yadav, MD
Consultant Pathologist