

Patient Name	Mrs. LAZZAWATI	Client Name	Arban Hospital	Specimen Received	12/06/2018
Age/Sex	62/F		Nuh	Specimen Type	Tissue
Patient ID	011806120125	Client Code	MolQ1684P	Collection Date	12/06/2018
Specimen ID	MOLQ/B-547/18	Ref. Doctor		Report Date	18/06/2018

SURGICAL PATHOLOGY REPORT

GALL BLADDER.

DIAGNOSIS

CHOLECYSTITIS AND CHOLELITHIASIS.

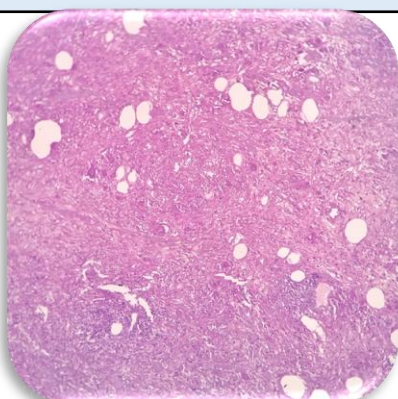

SPECIMEN

Gall Bladder.

GROSS

Received 5.2 x 3.2 cms long gall bladder. Cut section shows multiple tiny stones.

Microscopy

- Section examined shows ulcerative mucosa and rokitansky aschoff sinus with fibrocollagenous tissue.

Note : All biopsy specimen will be stored for 15 (fifteen)days, block and slides for 5(five) years only from the time of receipt at the laboratory. No request ,for any of the above ,will be entertained after the due date.

Reference

- Rosai and Ackerman's Surgical Pathology.
- Modern Surgical Pathology.

A handwritten signature in black ink, appearing to read 'Gulshan'.

Gulshan Yadav, MD
Consultant Pathologist