

Patient Name	Mr. SANDEEP DUGGAL	Client Name	Civil Hospital-P	Specimen Received	11/06/2018
Age/Sex	41/M	Client Code	MolQ1681P	Specimen Type	Tissue
Patient ID	011806110120	Ref. Doctor	DR SAURABH DESWAL	Collection Date	11/06/2018
Specimen ID	MOLQ/B-540/18			Report Date	18/06/2018

SURGICAL PATHOLOGY REPORT

WART SPECIMEN

DIAGNOSIS

WART.

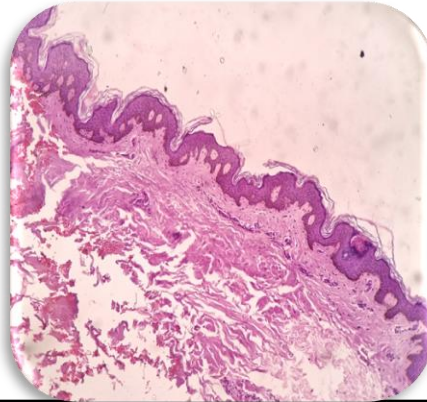

SPECIMEN

Wart Specimen.

GROSS

Received 1.0 x 1.0 cm greyish white tissue piece. E/A

Microscopy

1. Section examined shows Squamous epithelial lining with marked hyperkeratosis and mild hyperparakeratosis with melanin pigmentation in the basal layer.
2. No granuloma seen.
3. No malignant cells seen.

Note : All biopsy specimen will be stored for 15 (fifteen) days, block and slides for 5 (five) years only from the time of receipt at the laboratory. No request, for any of the above, will be entertained after the due date.

Reference

- i) Shafers 7th Edition,
- ii) Rosai and Ackerman's Surgical Pathology.
- ii) Modern Surgical Pathology.

Gulshan Yadav, MD
Consultant Pathologist