

Patient Name	Mrs. Sanjeeda	Client Name	City Path Lab, Sohna	Specimen Received	11/06/2018
Age/Sex	32/F	Client Code	MolQ1785P	Specimen Type	Tissue
Patient ID	011806110089	Ref. Doctor		Collection Date	11/06/2018
Specimen ID	MOLQ/B-538/18			Report Date	13/06/2018

SURGICAL PATHOLOGY REPORT

UTERUS WITH CERVIX.

DIAGNOSIS

HEMORRHAGIC CYST WITH TUBAL GRANULOMATOUS REACTION.

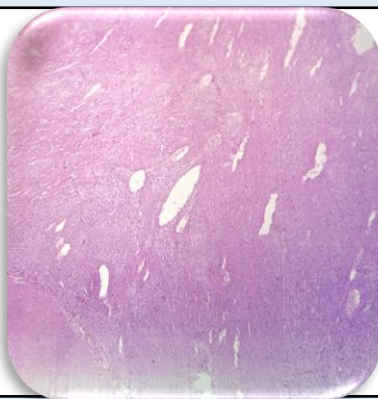

SPECIMEN

Uterus with Cervix.

GROSS

Received 4.0 x 3.8 cms uterus with cervix and bilateral adnexa. Ovary size: 5.0 x 4.8 cm and 4.0 x 3.5 cms.

A) Endometrium+Myometrium+Cervix, B) Ovary and Tube, C) Other ovary (Tube not seen).

A) Endometrium+Myometrium+Cervix, B) Ovary and Tube, C) Other ovary and Tube.

Microscopy

Section examined shows

A) Endometrium shows Proliferative phase.

Myometrium shows muscle bundles.

Cervix shows mononuclear inflammatory cells.

B) Ovary shows hemorrhagic cyst and Tube shows lymphocytes, multinucleated giant cells and necrosis.

C) Other ovary shows hemorrhagic cyst.

Note : All biopsy specimen will be stored for 15 (fifteen)days, block and slides for 5(five) years only from the time of receipt at the laboratory. No request ,for any of the above ,will be entertained after the due date.

**Gulshan Yadav, MD
Consultant Pathologist**

Reference

- i) Rosai and Ackerman's Surgical Pathology.
- ii) Modern Surgical Pathology.