

Patient Name	Mr. Saurabh Dhindwal	Client Name	Malhotra Diagnostics	Specimen Received	07/06/2018
Age/Sex	28/M		Gurgaon.	Specimen Type	Tissue
Patient ID	011806070152	Client Code	MolQ1475P	Collection Date	07/06/2018
Specimen ID	MOLQ/B-521/18	Ref. Doctor		Report Date	18/06/2018

SURGICAL PATHOLOGY REPORT

Multiple Lesion On Upper Back.

DIAGNOSIS

NON-SPECIFIC INFLAMMATION.

Note: Final Diagnosis Awaited after 2nd Opinion.



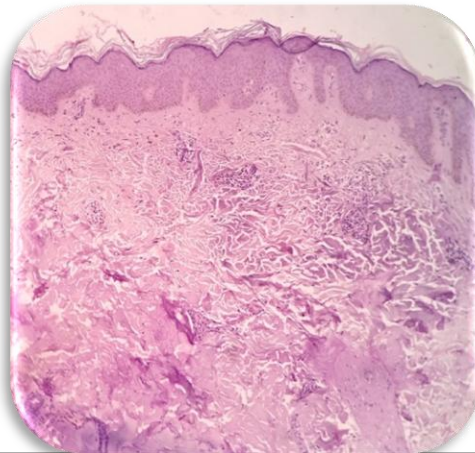

SPECIMEN

Multiple Lesion On Upper Back.

GROSS

Received tiny greyish white tissue piece.

Microscopy

1. Section examined shows Squamous epithelial lining with round to oval nucleus with mild hyperkeratosis. Dermis shows fibrocollagenous tissue, blood vessels and glands.
2. No granuloma seen.
3. No malignant cells seen.

Note : All biopsy specimen will be stored for 15 (fifteen)days, block and slides for 5(five) years only from the time of receipt at the laboratory. No request ,for any of the above ,will be entertained after the due date.

Reference

- i) Shafers 7th Edition,
- ii) Rosai and Ackerman's Surgical Pathology.
- ii) Modern Surgical Pathology.

Gulshan Yadav, MD
Consultant Pathologist