

Patient Name	Mr. M.RAFIQ/ARIW	Client Name	A-One Collection Centre,	Specimen Received	11/06/2018
Age/Sex	30/M		Jammu & Kashmir	Specimen Type	Tissue
Patient ID	041806100024	Client Code	MolQ1767P	Collection Date	11/06/2018
Specimen ID	MOLQ/B-537/18	Ref. Doctor	Wani Lab	Report Date	14/06/2018

SURGICAL PATHOLOGY REPORT

LEFT INGUINAL HERNIA.

DIAGNOSIS

HERNIAL SAC.

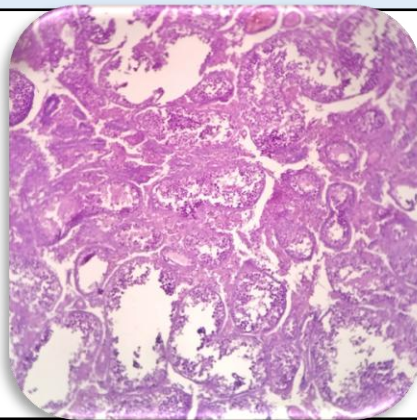

SPECIMEN

Left Inguinal Hernia.

GROSS

Received 7.0 x 6.2 cms testis with hernia sac.
A) Testis, B) Sac

Microscopy

1. Section examined shows seminiferous tubules with immature and mature spermatogenic cells with supporting cells.
2. Sac Shows mature adipose cells and fibrocollagenous tissue.
3. No granuloma seen.
4. No malignant cells seen.

Note : All biopsy specimen will be stored for 15 (fifteen) days, block and slides for 5 (five) years only from the time of receipt at the laboratory. No request, for any of the above, will be entertained after the due date.

Reference

- i) Rosai and Ackerman's Surgical Pathology.
- ii) Modern Surgical Pathology.

Gulshan Yadav, MD
Consultant Pathologist