

Patient Name	Mrs. Aarti	Client Name	Lifeaid Wellness Centre	Specimen Received	07/06/2018
Age/Sex	21/F	Client Code	MolQ1476CM	Specimen Type	Tissue
Patient ID	011806070117	Ref. Doctor		Collection Date	07/06/2018
Specimen ID	MOLQ/B-519/18			Report Date	13/06/2018

SURGICAL PATHOLOGY REPORT

BILATERAL TUBECTOMY.

DIAGNOSIS

RIGHT FALLOPIAN TUBE NO LINING EPITHELIUM.

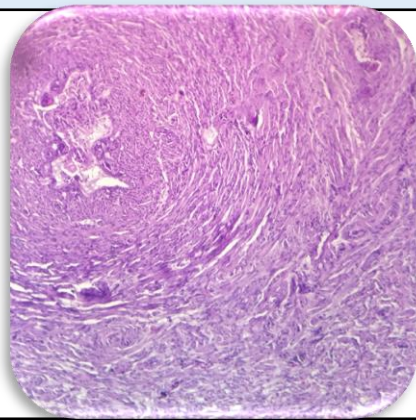

SPECIMEN

Bilateral Tubectomy.

GROSS

Received 1.0 x 0.5 cm greyish white tissue piece.

Microscopy

- Section examined shows fibrocollagenous tissue with blood vessels and muscle bundles. No luminal lining epithelium seen.

Note : All biopsy specimen will be stored for 15 (fifteen) days, block and slides for 5 (five) years only from the time of receipt at the laboratory. No request, for any of the above, will be entertained after the due date.

Reference

- Rosai and Ackerman's Surgical Pathology.
- Modern Surgical Pathology.

**Gulshan Yadav, MD
Consultant Pathologist**