

<b>Patient Name</b>	Master Sagar	<b>Client Name</b>	Vedic Hospital , Gurgaon.	<b>Specimen Received</b>	11/06/2018
<b>Age/Sex</b>	10/M	<b>Client Code</b>	MolQ1492CM	<b>Specimen Type</b>	Tissue
<b>Patient ID</b>	011806110017	<b>Ref. Doctor</b>		<b>Collection Date</b>	11/06/2018
<b>Specimen ID</b>	MOLQ/B-536/18			<b>Report Date</b>	12/06/2018

## SURGICAL PATHOLOGY REPORT

### APPENDIX.

#### DIAGNOSIS

**ACUTE APPENDICITIS.**

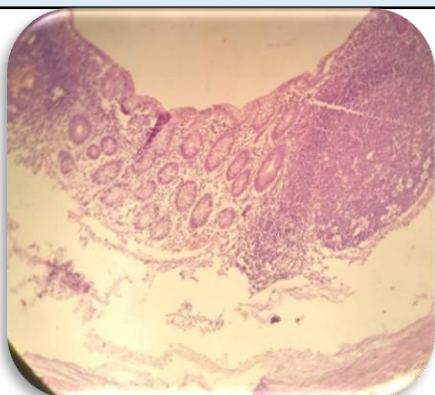

#### SPECIMEN

Appendix.

#### GROSS

Received 6.8 x 1.0 cms long appendix. Cross section shows faeco-lith.

#### Microscopy

1. Section examined shows lymphoid follicles with ulcerative mucosa.
2. Deeper tissue shows inflammatory cells.

**Note :** All biopsy specimen will be stored for 15 (fifteen)days, block and slides for 5(five) years only from the time of receipt at the laboratory. No request ,for any of the above ,will be entertained after the due date.

#### Reference

- i) Rosai and Ackerman's Surgical Pathology.
- ii) Modern Surgical Pathology.

**Gulshan Yadav, MD**  
Consultant Pathologist