

| | | | | | |
|---------------------|---------------|--------------------|------------------------------|--------------------------|------------|
| Patient Name | Mrs. Ramwati | Client Name | Gobind Hospital, Gurgaon. | Specimen Received | 09/06/2018 |
| Age/Sex | 65/F | Client Code | MolQ1232CM | Specimen Type | Tissue |
| Patient ID | 011806090191 | Ref. Doctor | | Collection Date | 09/06/2018 |
| Specimen ID | MOLQ/B-533/18 | | | Report Date | 11/06/2018 |

SURGICAL PATHOLOGY REPORT

UTERUS WITH CERVIX.

DIAGNOSIS

CHRONIC CERVICITIS.

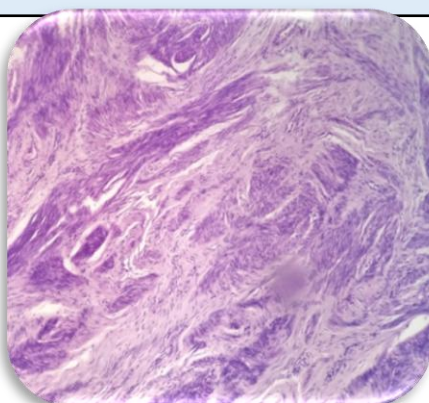

SPECIMEN

Uterus with Cervix.

GROSS

Received 10.1 x 6.3 cms uterus with cervix, endometrium thickness 1.5 cms, ovary 2.3 x 3.3 cms, 1.5 x 1.0 cms.

Microscopy

1. Section examined shows
 - A) Endometrium shows Proliferative phase.
Myometrium shows Superficial Adenomyosis.
Cervix shows mononuclear inflammatory cells.
 - B) Ovary and Tube unremarkable.
 - C) Other ovary and Tube unremarkable.

Note : All biopsy specimen will be stored for 15 (fifteen) days, block and slides for 5 (five) years only from the time of receipt at the laboratory. No request, for any of the above, will be entertained after the due date.

Reference

- i) Rosai and Ackerman's Surgical Pathology.
- ii) Modern Surgical Pathology.

A handwritten signature in black ink, appearing to read 'Gulshan', written over a light blue rectangular background.

Gulshan Yadav, MD
Consultant Pathologist