

Patient Name	Mrs. Kavita	Client Name	Patient Care Diagnostics,	Specimen Received	08/06/2018
Age/Sex	25/F		Faridabad	Specimen Type	Tissue
Patient ID	011806080247	Client Code	MolQ1774CM	Collection Date	08/06/2018
Specimen ID	MOLQ/B-526/18	Ref. Doctor	KISHAN SINGH HOSPITAL	Report Date	11/06/2018

SURGICAL PATHOLOGY REPORT

LYMPH NODE.

DIAGNOSIS

REACTIVE LYMPHADENITIS.

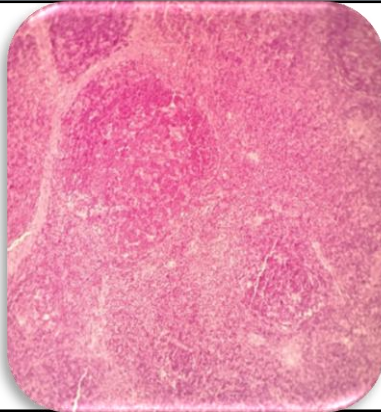

SPECIMEN

Lymph Node.

GROSS

Received 1.2 cm greyish white tissue piece.

Microscopy

1. Section examined shows preserved architecture of lymph node with lymphoid follicles having lymphocytes, centrocytes and centroblasts.
2. No granuloma seen.

Note : All biopsy specimen will be stored for 15 (fifteen) days, block and slides for 5 (five) years only from the time of receipt at the laboratory. No request ,for any of the above ,will be entertained after the due date.

Reference

- i) Rosai and Ackerman's Surgical Pathology.
- ii) Modern Surgical Pathology.

Gulshan Yadav, MD
Consultant Pathologist