

Patient Name	Mr. Hiralal	Client Name	Cygnus SuperSpeciality Hospital, Rewari	Specimen Received	08/06/2018
Age/Sex	33/M	Client Code	MolQ1687CM	Specimen Type	Tissue
Patient ID	011806080237	Ref. Doctor		Collection Date	08/06/2018
Specimen ID	MOLQ/B-525/18			Report Date	11/06/2018

SURGICAL PATHOLOGY REPORT

APPENDIX.

DIAGNOSIS

ACUTE APPENDICITIS.

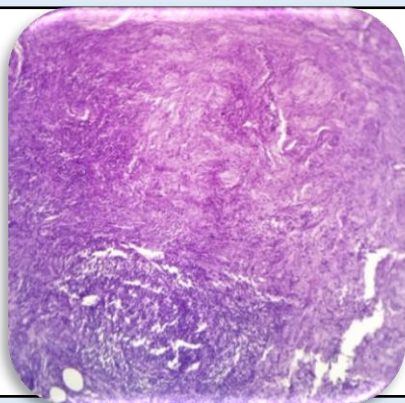

SPECIMEN

Appendix.

GROSS

Received 3.2 cm long appendix.

Microscopy

1. Section examined shows lymphoid follicles with ulcerative mucosa.
2. Deeper tissue shows inflammatory cells.

Note : All biopsy specimen will be stored for 15 (fifteen) days, block and slides for 5 (five) years only from the time of receipt at the laboratory. No request ,for any of the above ,will be entertained after the due date.

Reference

- i) Rosai and Ackerman's Surgical Pathology.
- ii) Modern Surgical Pathology.

A handwritten signature in black ink, appearing to read 'Gulshan', written over a light blue rectangular background.

**Gulshan Yadav, MD
Consultant Pathologist**