

Patient Name	Mr. Anita	Client Name	Civil Hospital-P, Gurgaon.	Specimen Received	08/06/2018
Age/Sex	30/F	Client Code	MolQ1681P	Specimen Type	Tissue
Patient ID	011806080128	Ref. Doctor		Collection Date	08/06/2018
Specimen ID	MOLQ/B-524/18			Report Date	11/06/2018

SURGICAL PATHOLOGY REPORT

GALL BLADDER.

DIAGNOSIS

CHOLECYSTITIS AND CHOLELITHIASIS.

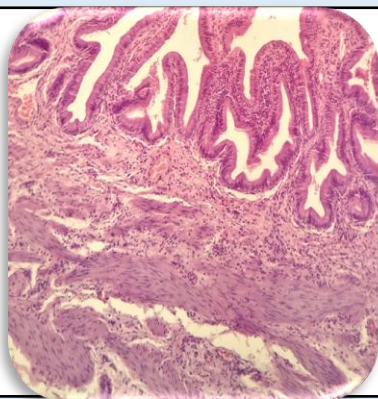

SPECIMEN

Gall Bladder.

GROSS

Received 6.3 x 2.1 cms long gall bladder. Cut section shows stones.

Microscopy

- Section examined shows ulcerative mucosa and Rokitansky-Aschoff sinuses with fibrocollagenous tissue.

Note : All biopsy specimen will be stored for 15 (fifteen) days, block and slides for 5 (five) years only from the time of receipt at the laboratory. No request, for any of the above, will be entertained after the due date.

Reference

- Rosai and Ackerman's Surgical Pathology.
- Modern Surgical Pathology.

Gulshan Yadav, MD
Consultant Pathologist