

Patient Name	Mrs. Kavita Sharma	Client Name	Lifeaid Wellness Centre.	Specimen Received	08/06/2018
Age/Sex	44/F	Client Code	MolQ1476CM	Specimen Type	Tissue
Patient ID	011806080001	Ref. Doctor		Collection Date	08/06/2018
Specimen ID	MOLQ/B-522/18			Report Date	09/06/2018

SURGICAL PATHOLOGY REPORT

GALL BLADDER.

DIAGNOSIS

CHOLECYSTITIS AND CHOLELITHIASIS.

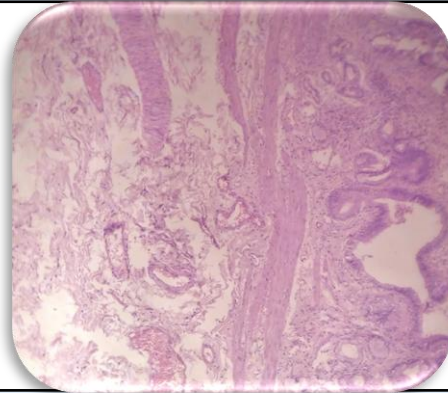

SPECIMEN

Molar Pregnancy.

GROSS

Received multiple greyish white tissue piece.

Microscopy

- Section examined shows ulcerative mucosa and rokitansky aschoff sinus with fibrocollagenous tissue.

Note : All biopsy specimen will be stored for 15 (fifteen)days, block and slides for 5(five) years only from the time of receipt at the laboratory. No request ,for any of the above ,will be entertained after the due date.

Reference

- Rosai and Ackerman's Surgical Pathology.
- Modern Surgical Pathology.

Gulshan Yadav, MD
Consultant Pathologist