

| | | | | | |
|---------------------|-------------------|--------------------|---------------------------|--------------------------|------------|
| Patient Name | Mrs. Kunika Singh | Client Name | Patient Care Diagnostics, | Specimen Received | 07/06/2018 |
| Age/Sex | 25/F | | Faridabad | Specimen Type | Tissue |
| Patient ID | 011806070070 | Client Code | MolQ1774CM | Collection Date | 07/06/2018 |
| Specimen ID | MOLQ/B-518/18 | Ref. Doctor | SHRI RAM CH.HOSPITAL | Report Date | 09/06/2018 |

SURGICAL PATHOLOGY REPORT

GALL BLADDER.

DIAGNOSIS

CHOLECYSTITIS AND CHOLELITHIASIS.

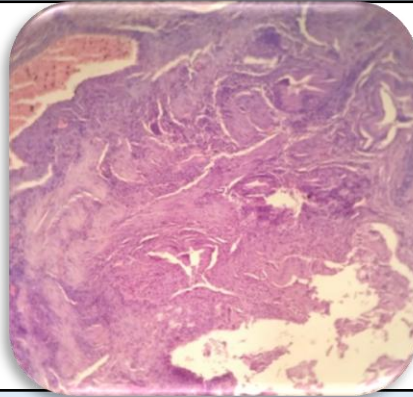

SPECIMEN

Molar Pregnancy.

GROSS

Received multiple greyish white tissue piece.

Microscopy

- Section examined shows ulcerative mucosa and rokitansky aschoff sinus with fibrocollagenous tissue.

Note : All biopsy specimen will be stored for 15 (fifteen)days, block and slides for 5(five) years only from the time of receipt at the laboratory. No request ,for any of the above ,will be entertained after the due date.

Reference

- Rosai and Ackerman's Surgical Pathology.
- Modern Surgical Pathology.

Gulshan Yadav, MD
Consultant Pathologist