

<b>Patient Name</b>	Mrs. Chavi	<b>Client Name</b>	Asian Diagnostic Centre, New Delhi.	<b>Specimen Received</b>	06/06/2018
<b>Age/Sex</b>	29/F	<b>Client Code</b>	MolQ1300CW	<b>Specimen Type</b>	Tissue
<b>Patient ID</b>	011806060173	<b>Ref. Doctor</b>		<b>Collection Date</b>	06/06/2018
<b>Specimen ID</b>	MOLQ/B-515/18			<b>Report Date</b>	09/06/2018

## SURGICAL PATHOLOGY REPORT

### MOLAR PREGNANCY.

#### DIAGNOSIS

**MOLAR PREGNANCY.**

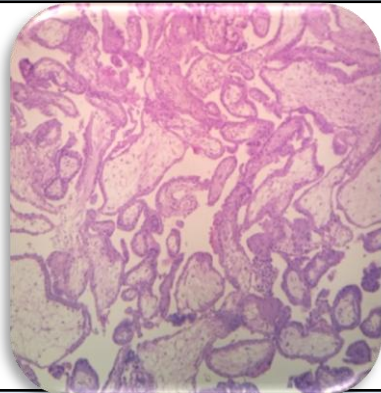

#### SPECIMEN

Molar Pregnancy.

#### GROSS

Received multiple greyish white tissue piece.

#### Microscopy

1. Section examined shows trophoblastic cells with hydrophic changes.
2. Section also shows decidual cells.

**Note :** All biopsy specimen will be stored for 15 (fifteen)days, block and slides for 5(five) years only from the time of receipt at the laboratory. No request ,for any of the above ,will be entertained after the due date.

#### Reference

- i) Rosai and Ackerman's Surgical Pathology.
- ii) Modern Surgical Pathology.

**Gulshan Yadav, MD**  
Consultant Pathologist