

Patient Name	Mrs. Poonam	Client	Civil Hospital, Gurgoan	Specimen Received	04/06/2018
Age/Sex	38/F	Client Code	MolQ1681P	Specimen Type	Tissue
Patient ID	011806040293	Ref. Doctor		Collection Date	04/06/2018
Specimen ID	MOLQ/B-512/18			Report Date	08/06/2018

SURGICAL PATHOLOGY REPORT

GALL BLADDER.

DIAGNOSIS

CHOLECYSTITIS WITH CHOLELITHIASIS.

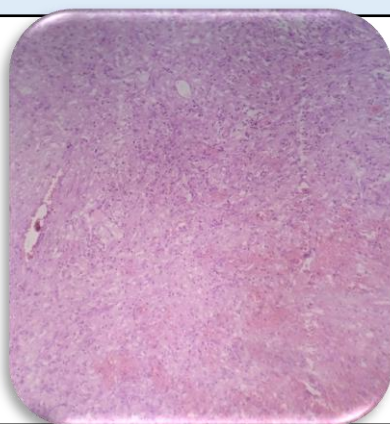

SPECIMEN

Gall Bladder

GROSS

Received 9.0 x 3.8 cms long gall bladder. Cut section shows stone.

Microscopy

1. Section examined shows ulcerative mucosa and rokitansky aschoff sinus with fibrocollagenous tissue.

Note : All biopsy specimen will be stored for 15 (fifteen) days, block and slides for 5 (five) years only from the time of receipt at the laboratory. No request, for any of the above, will be entertained after the due date.

Reference

- i) Rosai and Ackerman's Surgical Pathology.
- ii) Modern Surgical Pathology.



Gulshan Yadav, MD
Consultant Pathologist