

Patient Name	Ms. Sushma	Client	Samvedna Hospital	Specimen Received	01/06/2018
Age/Sex	20/F		Narnaul	Specimen Type	Tissue
Patient ID	011806010260	Client Code	MolQ1767P	Collection Date	01/06/2018
Specimen ID	MOLQ/B-500/18	Ref. Doctor		Report Date	08/06/2018

SURGICAL PATHOLOGY REPORT

SWELLING IN RIGHT ILEAC FOSSA.

DIAGNOSIS

BENIGN ADENXAL TUMOR.

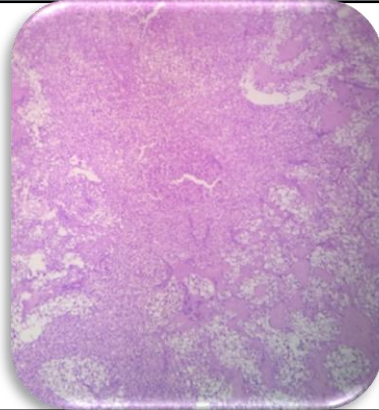

SPECIMEN

Swelling in Right Ileac Fossa

GROSS

Received 1.0 x 1.0 cms greyish white tissue piece.

Microscopy

1. Section examined shows mature adipose cells with cells having round to oval vesicular nucleus with mild anisonucleosis in between eosinophilic fibrin material and blood vessels.
2. Section shows well-encapsulation with fibrocollagenous tissue.
3. No granuloma seen.
4. No malignant cells seen.

Note : All biopsy specimen will be stored for 15 (fifteen)days, block and slides for 5(five) years only from the time of receipt at the laboratory. No request ,for any of the above ,will be entertained after the due date.

Reference

- i) Rosai and Ackerman's Surgical Pathology.
- ii) Modern Surgical Pathology.

Gulshan Yadav, MD
Consultant Pathologist