

Patient Name	Mr. Surendra	Client Name	Civil Hospital, Gurgaon	Specimen Received	01/06/2018
Age/Sex	60/M	Client Code	MolQ1681P	Specimen Type	Tissue
Patient ID	011806010244	Ref. Doctor	Dr. Saurabh Deshwal	Collection Date	01/06/2018
Specimen ID	MOLQ/B-499/18			Report Date	08/03/2018

SURGICAL PATHOLOGY REPORT

Testis.

DIAGNOSIS

ACUTE ON CHRONIC INFECTIVE LESION.

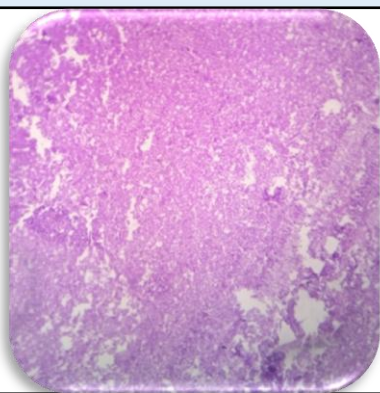

SPECIMEN

Testis.

GROSS

Received 10.0 x 5.0 cms testis with skin.

Cut section shows necrotic area.

A) Scrotum, B) Testis, C) Testis

Microscopy

1. Section examined shows effacement of testicular architecture with fibrocollagenous tissue with inflammatory cells, polymorphs, pus cells.
2. No malignant cells seen.
3. No granuloma seen.

Note : All biopsy specimen will be stored for 15 (fifteen) days, block and slides for 5 (five) years only from the time of receipt at the laboratory. No request, for any of the above, will be entertained after the due date.

Reference

- i) Rosai and Ackerman's Surgical Pathology.
- ii) Modern Surgical Pathology.

Gulshan Yadav, MD
Consultant Pathologist