<b>Patient Name</b>	Mrs. KIRAN BANSAL	<b>Client Name</b>	EHL Healthcare Pvt. Ltd.	<b>Specimen Received</b>	24/05/2018
<b>Age/Sex</b>	47/F			<b>Specimen Type</b>	Tissue
<b>Patient ID</b>	011805240227	<b>Client Code</b>	MolQ1456CM	<b>Collection Date</b>	24/05/2018
<b>Specimen ID</b>	MOLQ/B-451/18	<b>Ref. Doctor</b>		<b>Report Date</b>	04/06/2018

**SURGICAL PATHOLOGY REPORT**  
**MELANOTIC LESION (RIGHT ARM).**

**DIAGNOSIS**

**INTRADERMAL NEVUS.**



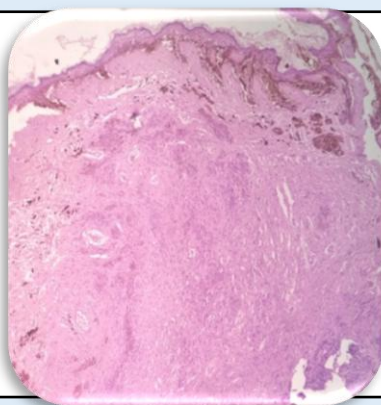

**SPECIMEN**

Right Arm.

**Microscopy**

- 1) Section examined shows squamous lining epithelium with presence of nervus cells with round to spindle shaped nucleus.
- 2) Scanty cytoplasm containing melanin pigment granules arranged in sheets infiltrating the superficial part of stroma, well separated from the surrounding fibrocollagenous tissue.
- 3) No granuloma seen.
- 4) No malignant cell seen.

**Note :** All biopsy specimen will be stored for 15 (fifteen) days, block and slides for 5 (five) years only from the time of receipt at the laboratory. No request ,for any of the above ,will be entertained after the due date.

**Reference**

- i) Rosai and Ackerman's Surgical Pathology.
- ii) Modern Surgical Pathology.

**GROSS**

- 1) Received tiny greyish white tissue piece.



**Gulshan Yadav, MD**  
**Consultant Pathologist**