

Patient Name	Mrs. RAJA / ARIN	Client Name	A-ONE COLLECTION	Specimen Received	15/05/2018
Age/Sex	55/F		CENRE, J&K.	Specimen Type	Tissue
Patient ID	041805040023	Client Code	MolQ1767P	Collection Date	15/05/2018
Specimen ID	MOLQ/B-358/18	Ref. Doctor		Report Date	18/05/2018

SURGICAL PATHOLOGY REPORT

GALL BLADDER.

DIAGNOSIS

CHOLECYSTITIS WITH CHOLELITHIASIS.

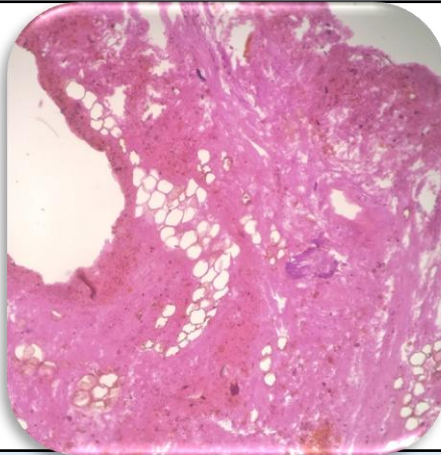

SPECIMEN

Gall Bladder

GROSS

- Received 8.0 x 2.2 cm long gall bladder. Cut section shows stone.

Microscopy

- Section examined shows ulcerative mucosa and Rokitansky-Aschoff sinuses with fibrocollagenous tissue.

Note : All biopsy specimen will be stored for 15 (fifteen) days, block and slides for 5 (five) years only from the time of receipt at the laboratory. No request, for any of the above, will be entertained after the due date.

Reference

- Rosai and Ackerman's Surgical Pathology.
- Modern Surgical Pathology.

Gulshan Yadav, MD
Consultant Pathologist