

Patient Name	Mrs. RAJESH DEVI	Client Name	NISHA DIAGNOSTIC CENTRE	Specimen Received	03/05/2018
Age/Sex	45/F			Specimen Type	Tissue
Patient ID	011805030206	Client Code	MolQ1588P	Collection Date	04/05/2018
Specimen ID	MOLQ/B-349/18	Ref. Doctor		Report Date	07/052018

SURGICAL PATHOLOGY REPORT
FIBROID.

DIAGNOSIS

LEIOMYOMA.

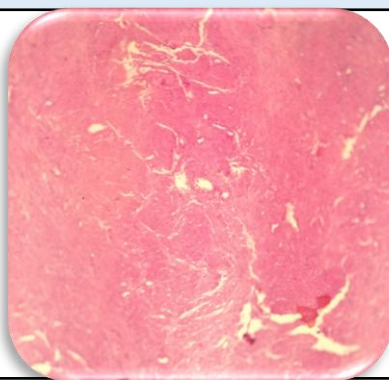

SPECIMEN

Fibroid

GROSS

1) Received 1.0 x 2.0 cm greyish white tissue piece.

Microscopy

- 1) Section examined shows interlacing muscle bundle, having oval nucleus.
- 2) No malignant and no granuloma seen.

Note : All biopsy specimen will be stored for 15 (fifteen) days, block and slides for 5 (five) years only from the time of receipt at the laboratory. No request ,for any of the above ,will be entertained after the due date.

Reference

- i) Rosai and Ackerman's Surgical Pathology.
- ii) Modern Surgical Pathology.

A handwritten signature in black ink, appearing to read 'Gulshan'. The signature is written in a cursive style and is positioned above the printed name of the consultant pathologist.

Gulshan Yadav, MD
Consultant Pathologist