

Patient Name	Mrs. RAFAQA C BANDY	Client Name	A-ONE COLLECTION CENTRE	Specimen Received	03/05/2018
Age/Sex	30 /F		JAMMU AND KASHMIR	Specimen Type	Tissue
Patient ID	041805010001	Client Code	MolQ1767P	Collection Date	01/05/2018
Specimen ID	MOLQ/B-343/18	Ref. Doctor	WANI LAB	Report Date	05/05/2018

SURGICAL PATHOLOGY REPORT GALL BLADDER.

DIAGNOSIS

CHOLECYSTITIS WITH CHOLELITHIASIS.

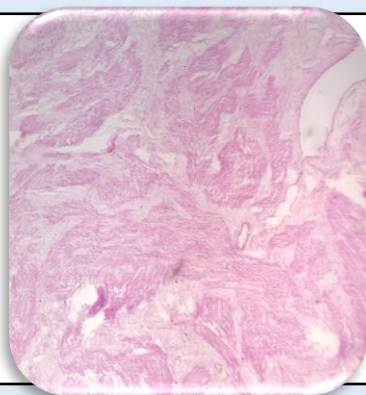

SPECIMEN

Gall bladder.

GROSS

- 1) Received 6.0 x 2.3 cm long gall bladder.
- 2) Already cut open with out stone.

Microscopy

- 1) Section examined shows autolytic change ulcerative mucosa and rokitansky aschoff sinus with fibrocollagenous tissue.

Note : All biopsy specimen will be stored for 15 (fifteen) days, block and slides for 5 (five) years only from the time of receipt at the laboratory. No request ,for any of the above ,will be entertained after the due date.

Reference

- i) Rosai and Ackerman's Surgical Pathology.
- ii) Modern Surgical Pathology.

A handwritten signature in black ink, appearing to read 'Gulshan', written over a light blue rectangular background.

Gulshan Yadav, MD
Consultant Pathologist