Patient Name Age/Sex Patient ID Specimen ID Mr. KULDEEP 19 /M 011805030035 MOLQ/B-348/18 Client Name Client Code Ref. Doctor CHIRAG DIAGNOSTIC, GURGAON MolQ1214CM

Specimen Received Specimen Type Collection Date Report Date 03/05/2018 Tissue 03/05/2018 05/05/2018

SURGICAL PATHOLOGY REPORT GALL BLADDER.

DIAGNOSIS

CHOLECYSTITIS WITH CHOLELITHIASIS.

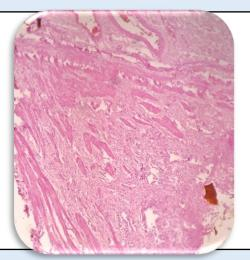

SPECIMEN Gall bladder. GROSS

1) Received 5.1 x 2.3 cm long gall bladder with stone.

Microscopy

1) Section examined shows ulcerative mucosa and rokitansky aschoff sinus with fibrocollagenous tissue.

Note : All biopsy specimen will be stored for 15 (fifteen) days, block and slides for 5 (five) years only from the time of receipt at the laboratory. No request ,for any of the above ,will be entertained after the due date.

Reference

i) Rosai and Ackerman's Surgical Pathology.

ii) Modern Surgical Pathology.

Just

Gulshan Yadav, MD Consultant Pathologist

Report generated at MolQ Laboratory, Gurgaon