

Patient Name Mr. SUNIL
S/O SUNDERLAL
Age/Sex 43 /M
Patient ID 011804300236
Specimen ID MOLQ/B-340/18

Client Name HEALTH MEDICOS,
ROHTAK
Client Code MolQ1394CM
Ref. Doctor

Specimen Received 30/04/2018
Specimen Type Tissue
Collection Date 30/04/2018
Report Date 03/04/2018

SURGICAL PATHOLOGY REPORT
GALL BLADDER.

DIAGNOSIS

CHOLECYSTITIS WITH CHOLELITHIASIS.

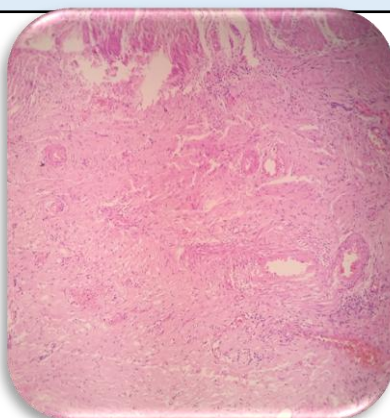

SPECIMEN

Gall bladder.

GROSS

- 1) Received 8.0 x 2.2 cm long gall bladder.
- 2) Cut section shows stone.

Microscopy

- 1) Section examined shows ulcerative mucosa and rokitansky aschoff sinus with fibrocollagenous tissue.

Note : All biopsy specimen will be stored for 15 (fifteen) days, block and slides for 5 (five) years only from the time of receipt at the laboratory. No request ,for any of the above ,will be entertained after the due date.

Reference

- i) Rosai and Ackerman's Surgical Pathology.
- ii) Modern Surgical Pathology.

A handwritten signature in black ink, appearing to read 'Gulshan', written over a light blue rectangular background.

Gulshan Yadav, MD
Consultant Pathologist