

<b>Patient Name</b>	Mrs. SURIYA KALOOSA	<b>Client Name</b>	A-One Collection Centre, Jammu & Kashmir	<b>Specimen Received</b>	27/04/2018
<b>Age/Sex</b>	44/F	<b>Client Code</b>	MolQ1767P	<b>Specimen Type</b>	Tissue
<b>Patient ID</b>	041804270001	<b>Ref. Doctor</b>	HEALTH CREASANT, Jammu & Kashmir	<b>Collection Date</b>	27/04/2018
<b>Specimen ID</b>	MOLQ/B-333/18			<b>Report Date</b>	30/04/2018

## SURGICAL PATHOLOGY REPORT

### RIGHT FOREARM (PYOGENIC GRANULOMA).

#### DIAGNOSIS

**BENIGN ADNEXAL LESION WITH NON-SPECIFIC INFLAMMATION.**



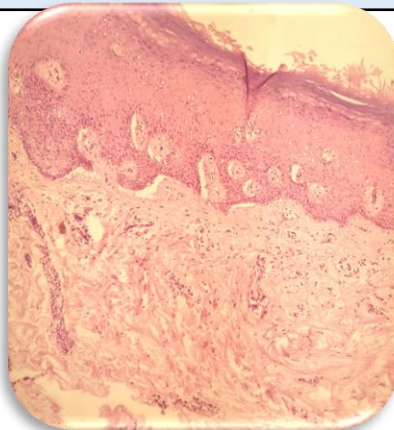

#### SPECIMEN

Right forearm (pyogenic granuloma)

#### GROSS

1) Received 1.0 x 1.0 cm greyish white tissue piece.

#### Microscopy

- 1) Section examined shows Squamous lining epithelium having small round nucleus with mild hyperkeratosis, small blood vessels and inflammatory infiltrate cell.
- 2) No malignant and no granuloma seen.

**Note :** All biopsy specimen will be stored for 15 (fifteen) days, block and slides for 5 (five) years only from the time of receipt at the laboratory. No request ,for any of the above ,will be entertained after the due date.

#### Reference

- i) Rosai and Ackerman's Surgical Pathology.
- ii) Modern Surgical Pathology.

**Gulshan Yadav, MD**  
**Consultant Pathologist**

*Report generated at MolQ Laboratory, Gurgaon*