

Patient Name Mr. NITIN
Age/Sex 07 /M
Patient ID 011804240294
Specimen ID MOLQ/B-330/18

Client Name SARASWATI HOSPITAL
Client Code
Ref. Doctor

Specimen Received 24/04/2018
Specimen Type Tissue
Collection Date 24/04/2018
Report Date 27/04/2018

SURGICAL PATHOLOGY REPORT

TONSIL.

DIAGNOSIS

ADENO TONSILITIS.

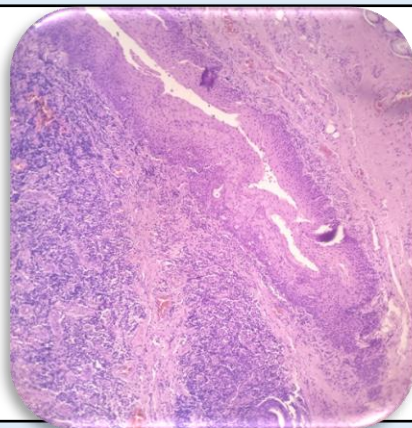

SPECIMEN

Tonsil

GROSS

1) Received two tissue pieces 2.0 x 3.0 cm greyish white.

Microscopy

- 1) Section examined shows lining epithelium with lymphoid follicle and mononuclear inflammatory cells.
- 2) No malignant and no granuloma seen.

Note : All biopsy specimen will be stored for 15 (fifteen) days, block and slides for 5 (five) years only from the time of receipt at the laboratory. No request ,for any of the above ,will be entertained after the due date.

Reference

- i) Rosai and Ackerman's Surgical Pathology.
- ii) Modern Surgical Pathology.

A handwritten signature in black ink, appearing to read 'Gulshan'.

Gulshan Yadav, MD
Consultant Pathologist