

Patient Name Mr. AJAY
Age/Sex 35 /M
Patient ID 011804240197
Specimen ID MOLQ/B-329/18

Client Name ARBAN HOSPITAL
Client Code MolQ1684P
Ref. Doctor

Specimen Received 24/04/2018
Specimen Type Tissue
Collection Date 24/04/2018
Report Date 27/04/2018

SURGICAL PATHOLOGY REPORT GALL BLADDER.

DIAGNOSIS

CHOLECYSTITIS WITH CHOLELITHIASIS.

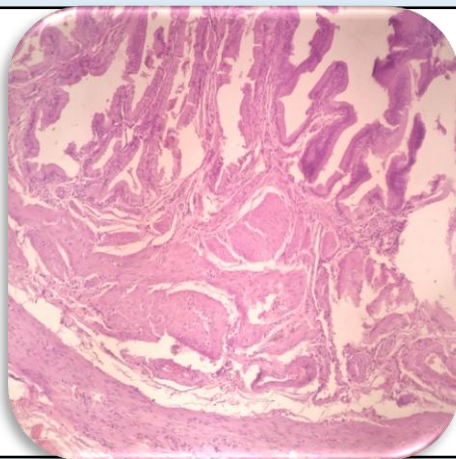

SPECIMEN

Gall bladder.

GROSS

- 1) Received 6.3 x 1.2 cm long gall bladder.
- 2) Already cut open with stone.

Microscopy

- 1) Section examined shows ulcerative mucosa and rokitansky aschoff sinus with fibrocollagenous tissue.

Note : All biopsy specimen will be stored for 15 (fifteen) days, block and slides for 5 (five) years only from the time of receipt at the laboratory. No request ,for any of the above ,will be entertained after the due date.

Reference

- i) Rosai and Ackerman's Surgical Pathology.
- ii) Modern Surgical Pathology.

A handwritten signature in black ink, appearing to read 'Gulshan', written over a light blue rectangular background.

Gulshan Yadav, MD
Consultant Pathologist