

Patient Name	Mrs. GEETA	Client Name	ARBAN HOSPITAL	Specimen Received	20/04/2018
Age/Sex	35/F	Client Code	MolQ1684P	Specimen Type	Tissue
Patient ID	011804200217	Ref. Doctor		Collection Date	20/04/2018
Specimen ID	MOLQ/B-315/18			Report Date	24/04/2018

SURGICAL PATHOLOGY REPORT
GALL BLADDER.

DIAGNOSIS

CHOLECYSTITIS WITH CHOLELITHIASIS.

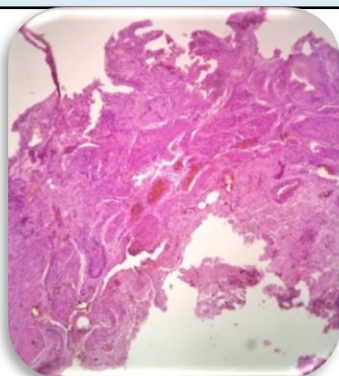

SPECIMEN

Gall bladder.

GROSS

- 1) Received 5.2 x 2.3 cm gall bladder.
- 2) Cut section shows stone.

Microscopy

- 1) Section examined shows ulcerative mucosa and rokitansky aschoff sinus with fibrocollagenous tissue.

Note : All biopsy specimen will be stored for 15 (fifteen) days, block and slides for 5 (five) years only from the time of receipt at the laboratory. No request ,for any of the above ,will be entertained after the due date.

Reference

- i) Rosai and Ackerman's Surgical Pathology.
- ii) Modern Surgical Pathology.

A handwritten signature in black ink, appearing to read 'Gulshan', written over a light blue rectangular background.

Gulshan Yadav, MD
Consultant Pathologist