

<b>Patient Name</b>	Mrs. DEEPIKA	<b>Client Name</b>	CYGNUS SUPERSPECIALITY	<b>Specimen Received</b>	20/04/2018
<b>Age/Sex</b>	40/F		HOSPITAL, REWARI.	<b>Specimen Type</b>	Tissue
<b>Patient ID</b>	011804200162	<b>Client Code</b>	MoIQ1687CM	<b>Collection Date</b>	20/04/2018
<b>Specimen ID</b>	MOLQ/B-312/18	<b>Ref. Doctor</b>		<b>Report Date</b>	24/04/2018

## **SURGICAL PATHOLOGY REPORT**

### **UTERUS WITH CERVIX.**

#### **DIAGNOSIS**

**LEIOMYOMA.**

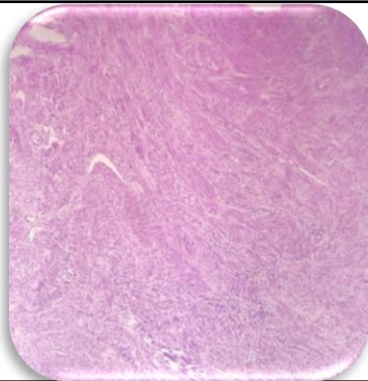

#### **SPECIMEN**

Uterus with cervix

#### **GROSS**

- 1) Received 11.0 x 5.2 cm uterus with cervix.
- 2) Cut section shows 3.0 x 3.0 cm fibroid.

#### **Microscopy**

- 1) Section examined shows small endometrial gland in proliferative phase.
- 2) Myometrium shows muscle bundle.
- 3) Cervix shows mononuclear inflammatory cell.
- 4) Fibroid shows muscle bundle.

**Note :** All biopsy specimen will be stored for 15 (fifteen) days, block and slides for 5 (five) years only from the time of receipt at the laboratory. No request ,for any of the above ,will be entertained after the due date.

#### **Reference**

- i) Rosai and Ackerman's Surgical Pathology.
- ii) Modern Surgical Pathology.

**Gulshan Yadav, MD**  
**Consultant Pathologist**