

Patient Name	Mrs. SHABNAM / PAPACHAN	Client Name	A-One Collection Centre, Jammu & Kashmir	Specimen Received	19/04/2018
Age/Sex	22/F	Client Code		Specimen Type	Tissue
Patient ID	041804170068	Ref. Doctor		Collection Date	17/04/2018
Specimen ID	MOLQ/B-308/18			Report Date	21/04/2018

SURGICAL PATHOLOGY REPORT

APPENDIX.

DIAGNOSIS

ACUTE APPENDICITIS .

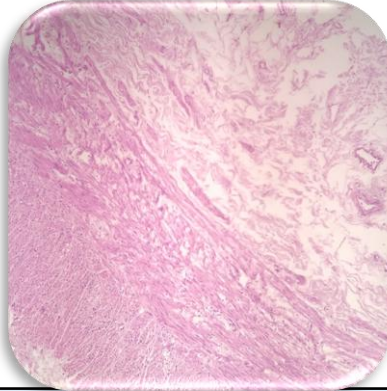

SPECIMEN

Appendix .

GROSS

- Received 5.2 x 1.1 cm long appendix with mesoappendix.

Microscopy

1) Section examined shows sub mucosal glands, (Fibrocollagenous tissue) Blood vessel and inflammatory cell.

Note : All biopsy specimen will be stored for 15 (fifteen) days, block and slides for 5 (five) years only from the time of receipt at the laboratory. No request ,for any of the above ,will be entertained after the due date.

Reference

- Rosai and Ackerman's Surgical Pathology.
- Modern Surgical Pathology.

Gulshan Yadav, MD
Consultant Pathologist