

Patient Name	Mrs. CHANDER PAL	Client Name	ARBAN HOSPITAL	Specimen Received	19/04/2018
Age/Sex	19/M	Client Code	MolQ1684P	Specimen Type	Tissue
Patient ID	011804190182	Ref. Doctor		Collection Date	19/04/2018
Specimen ID	MOLQ/B-309/18			Report Date	21/04/2018

SURGICAL PATHOLOGY REPORT

APPENDIX.

DIAGNOSIS

ACUTE APPENDICITIS .

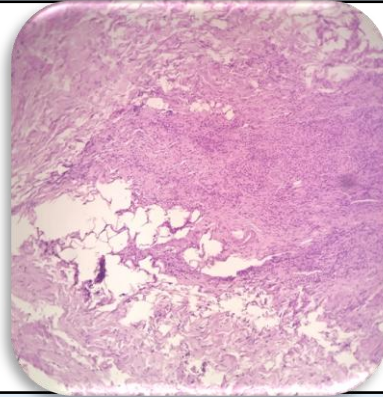

SPECIMEN

Appendix .

GROSS

1) Received 4.0 x 1.2 cm tissue piece.

Microscopy

1)Section examined shows sub mucosal glands, (Fibrocollagenous tissue) Blood vessel and inflammatory cell.

Note : All biopsy specimen will be stored for 15 (fifteen) days, block and slides for 5 (five) years only from the time of receipt at the laboratory. No request ,for any of the above ,will be entertained after the due date.

Reference

- i) Rosai and Ackerman's Surgical Pathology.
- ii) Modern Surgical Pathology.

Gulshan Yadav, MD
Consultant Pathologist