

Patient Name	Mrs. GUDDI DEVI	Client Name	ACCUTARE PATH (C),	Specimen Received	18/04/2018
Age/Sex	45/F		AGRA	Specimen Type	Tissue
Patient ID	011804180207	Client Code	MolQ1671CM	Collection Date	18/04/2018
Specimen ID	MOLQ/B-306/18	Ref. Doctor	Dr. JYOTI GUPTA	Report Date	21/04/2018

SURGICAL PATHOLOGY REPORT
UTERUS WITH CERVIX WITH BILATERAL ADNEXA.

DIAGNOSIS

CHRONIC CERVICITIS.

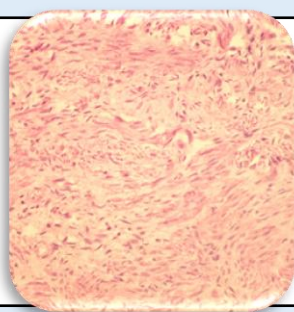

SPECIMEN

Uterus with cervix with bilateral adnexa.

GROSS

- 1) Received 10.0 x 4.2 cm uterus with cervix already cut open with bilateral adnexa.
- 2) Ovary size 3.0 x3.0 cm and other ovary size 2.0 x 2.0 cm.
- 3) One ovary shows small cyst size 3x3.2cm uniloculated. Cut surface shows stroller fluid.

Microscopy

- 1) Section examined shows small endometrial gland with proliferative phase.
- 2) Myometrium shows muscle bundle.
- 3) Ovary shows haemorrhagic and luteal cyst and fallopian tube unremarkable.
- 4) Other ovary shows simple cyst and fallopian tube unremarkable.

Note : All biopsy specimen will be stored for 15 (fifteen) days, block and slides for 5 (five) years only if receipt at the laboratory. No request ,for any of the above ,will be entertained after the due date.

Reference

- i) Rosai and Ackerman's Surgical Pathology.
- ii) Modern Surgical Pathology.

Gulshan Yadav, MD
Consultant Pathologist