

Patient Name	Mrs. SANTOSH KUMARI	Client Name	GOBIND HOSPITAL,	Specimen Received	15/04/2018
Age/Sex	53/F		Gurgaon.	Specimen Type	Tissue
Patient ID	011804150139	Client Code	MolQ1232CM	Collection Date	15/04/2018
Specimen ID	MOLQ/B-296/18	Ref. Doctor		Report Date	19/04/2018

SURGICAL PATHOLOGY REPORT

SEBACEOUS CYST BACK

DIAGNOSIS

SUGGESTIVE OF FIBROLIPOMA.

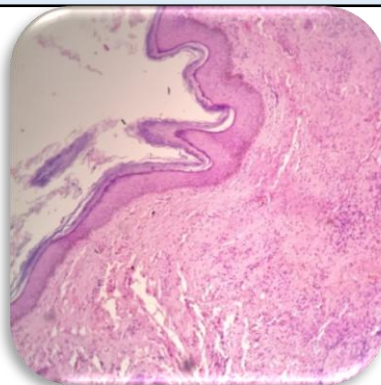

SPECIMEN

Sebaceous cyst back.

GROSS

- 1) Received multiple greyish white tissue 1.0 x 1.0 cm pieces.

Microscopy

- 1) Section examined shows mature adipose cell with fibrocollagenous tissue and blood vessels.
- 2) No malignant cells and no granuloma seen.

Note : All biopsy specimen will be stored for 15 (fifteen) days, block and slides for 5 (five) years only from the time of receipt at the laboratory. No request ,for any of the above ,will be entertained after the due date.

Reference

- i) Rosai and Ackerman's Surgical Pathology.
- ii) Modern Surgical Pathology.

Gulshan Yadav, MD
Consultant Pathologist